## Mišići ruku

Napisao Aleksandar Stanišić

---



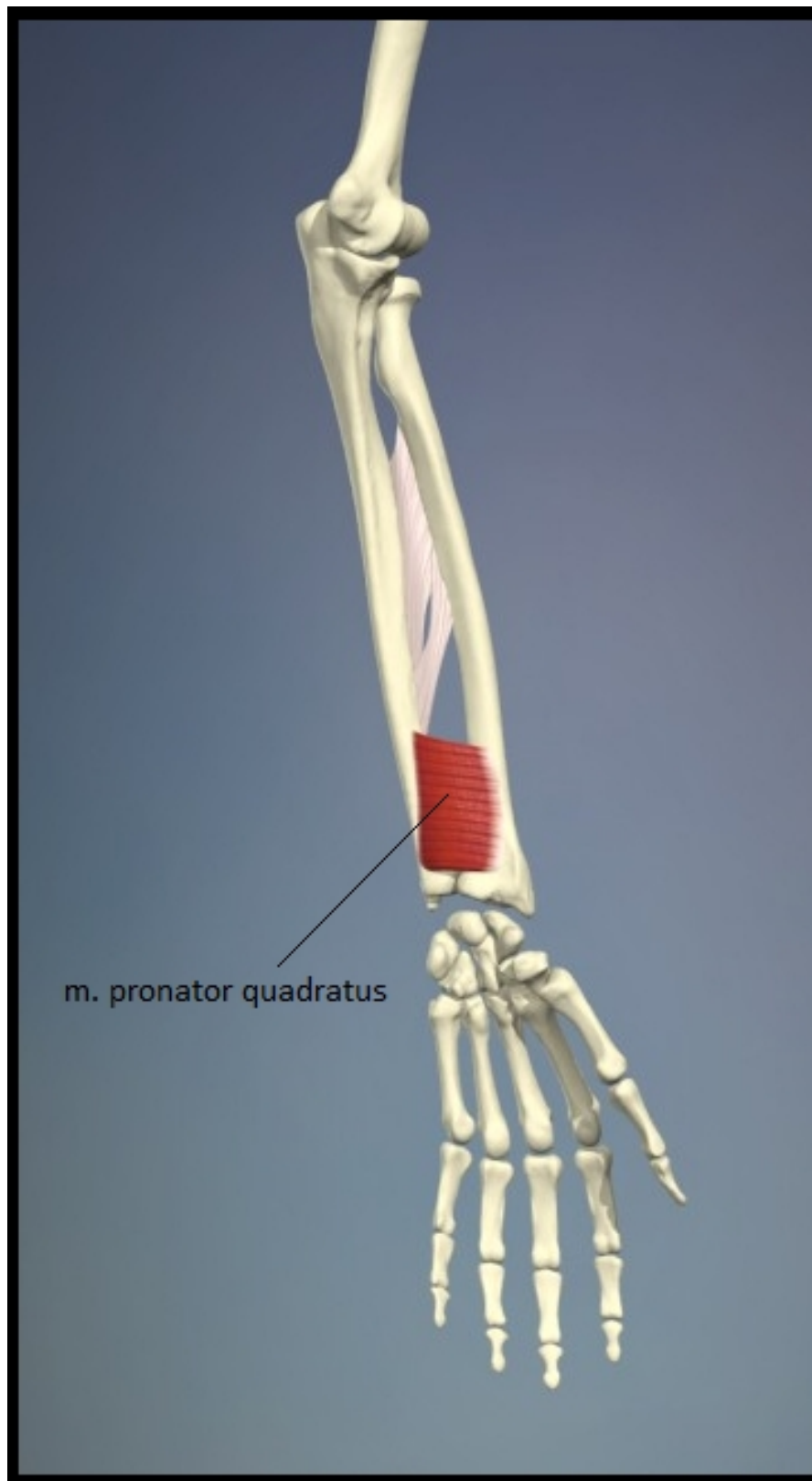

## Mišići ruku

Napisao Aleksandar Stanišić

---

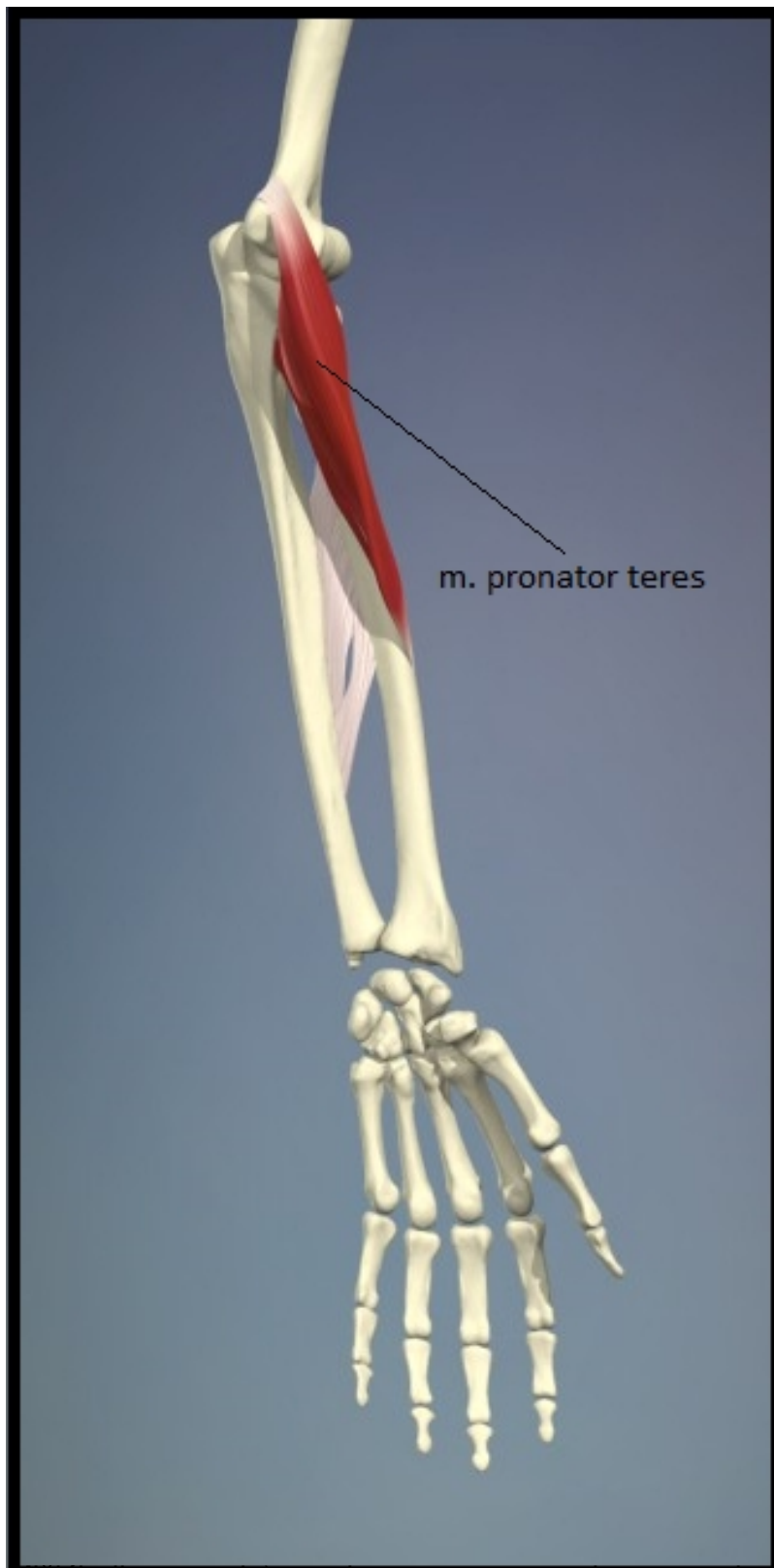

(pisci) m. pronator teres i m. pronator quadratus su glavni pronatori podlaktice

## Mišići ruku

Napisao Aleksandar Stanišić

---



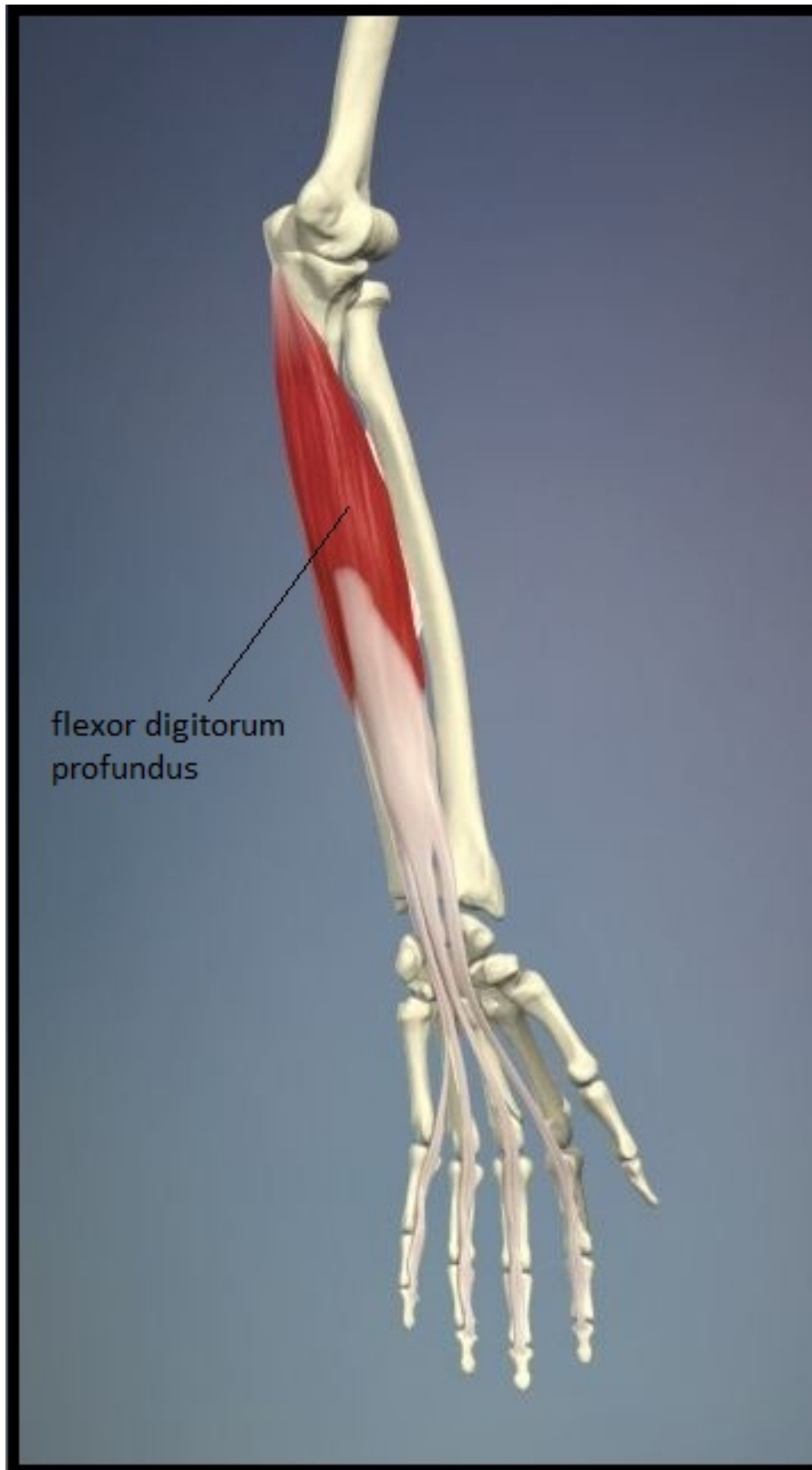

## Mišići ruku

Napisao Aleksandar Stanišić

---



Flexor digitorum superficialis

Prstiški pregibač prstiju (m. flexor digitorum superficialis), Prstiški pregibač prstiju (m. flexor digitorum superficialis)

## Mišići ruku

Napisao Aleksandar Stanišić

---



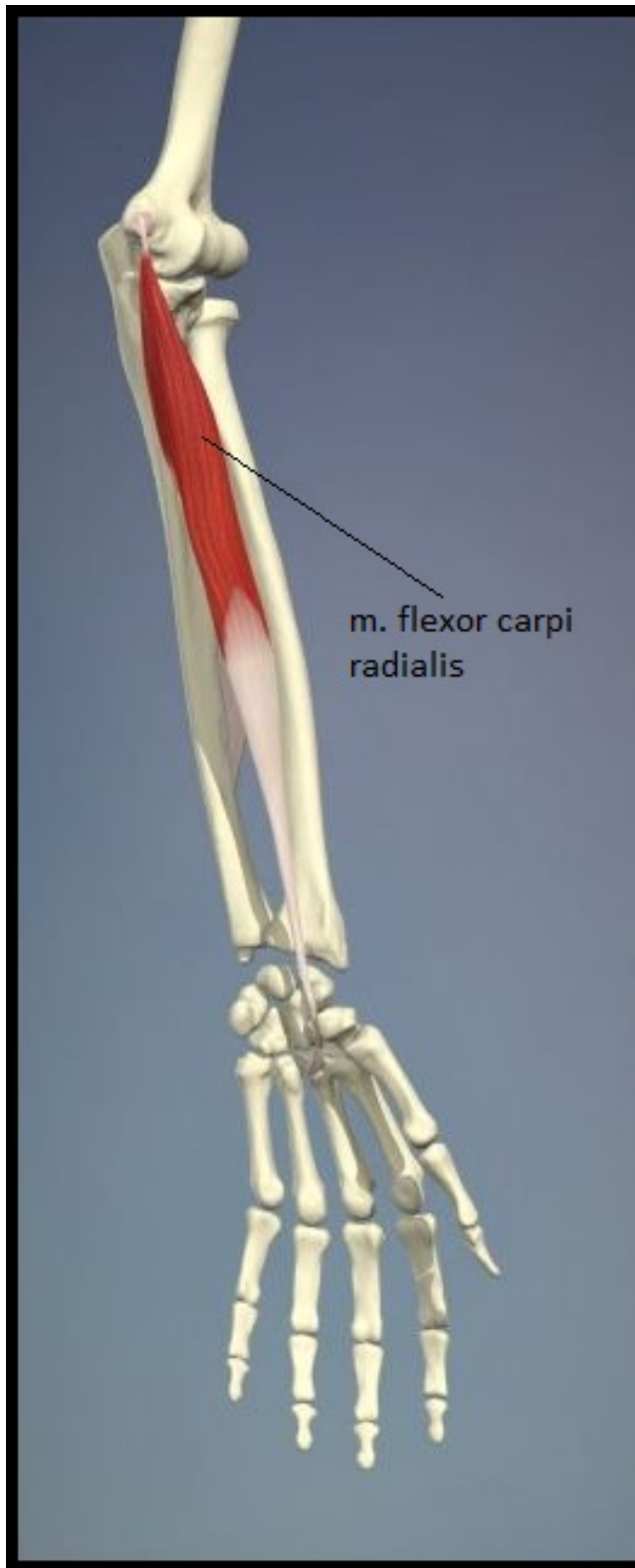

## Mišići ruku

Napisao Aleksandar Stanišić

---



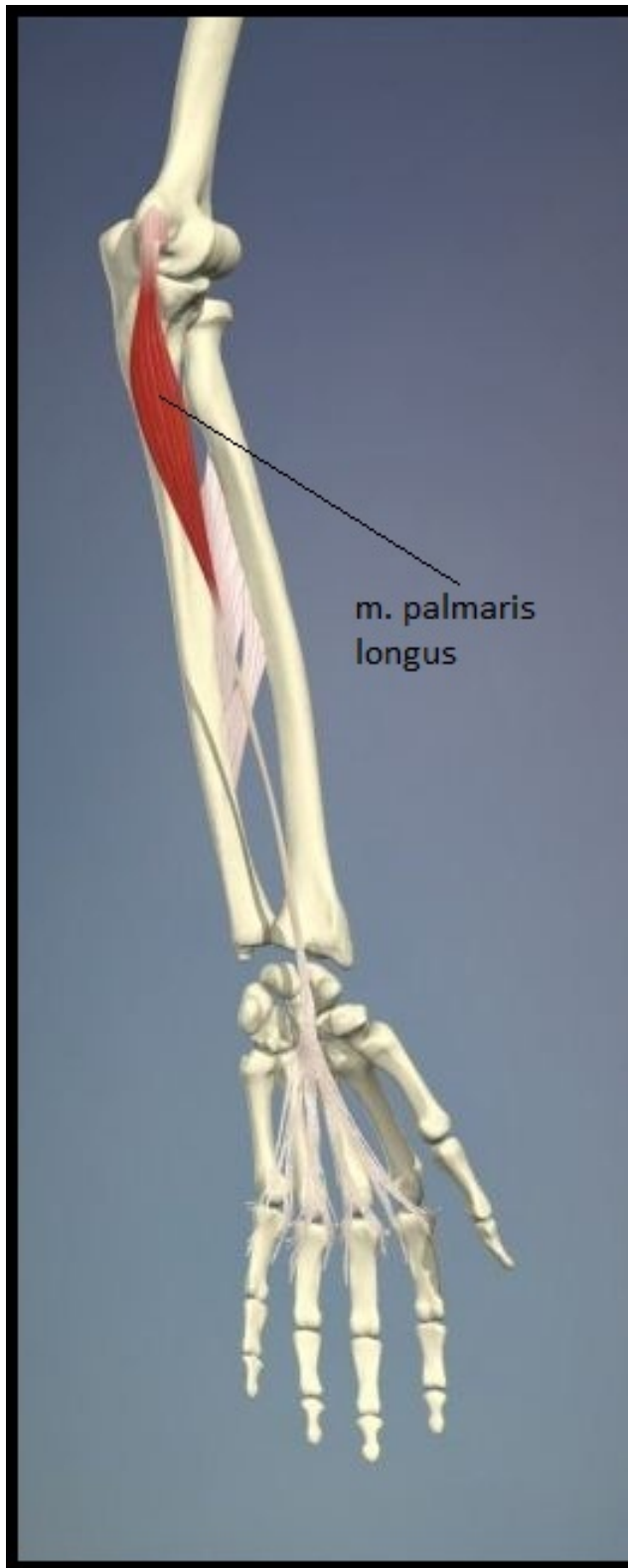

## Mišići ruku

Napisao Aleksandar Stanišić

---



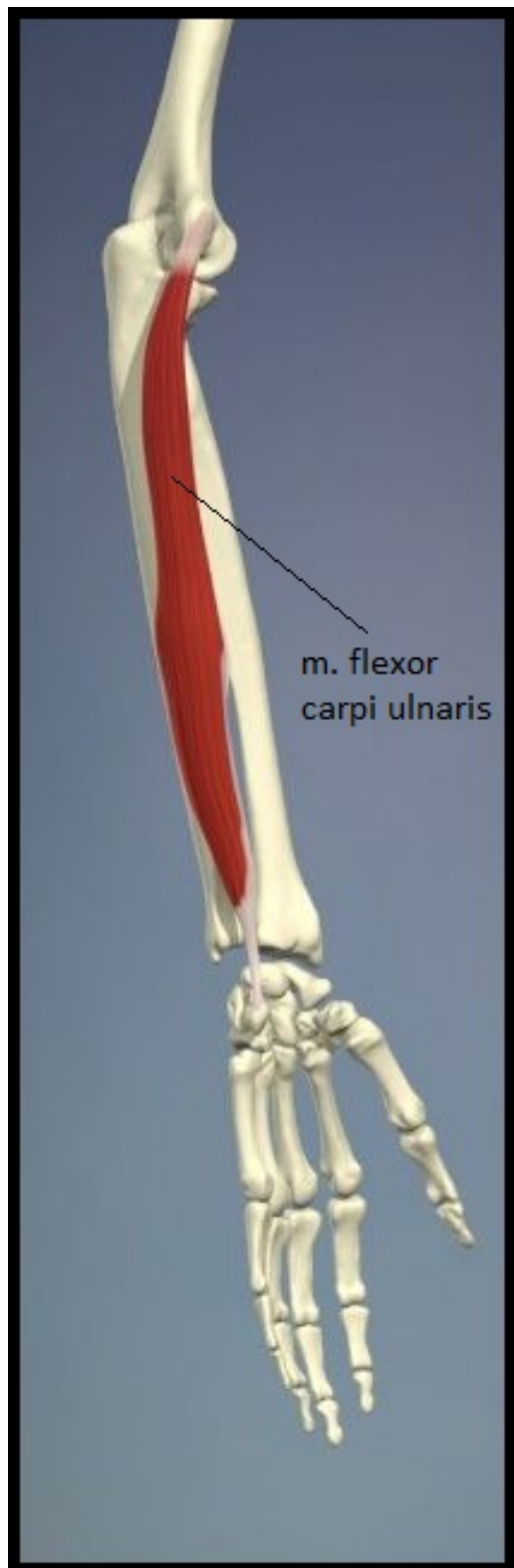

[www.premiapictures.com/](http://www.premiapictures.com/) palmaris longus i m. flexor carpi ulnaris su glavni flexori šake.